	MCP#:	
Original HCCSJ results:	Specimen #	98: SU9388
	ER/PR	N/N
	Diagnosis	High grade DCIS
Mount Sinai results	Diagnosis	DCIS
Current Status	Specimen #	98: SU9388 notes 8mm invasive with
		background of DCIS
	MCP#:	
Original HCCSJ results	Specimen #	97: SU007090
	ER/PR	N/N
	Diagnosis	1.5 mm invasive
Mount Sinai results:	Diagnosis	DCIS
Current Status		97: SU007090 1.2 mm invasive

Debbie.....these are the files...

Region	Patient Name	Category
Eastern		Invasive Cancer
		(Heather to check on ER/PR
		Awaiting review
Central		Bev carter asking for opinion
		to o'Malley in Mt Sinai on this
		caseappears benign
		Get the chart: How was this
		dealt with after the diagnosis
		was made
		Was invasive 1.5 mm At least
		DCIS at this moment but in
		2000going to rule out
		microinvasion on block
Western		Paneled: confirmed
		infiltrating ductal carconma
		2 reports; invasive diagnosis
		with positive ER/PR
		Confirmed infiltrating

## <u>Other</u>

MCP# Specimen number SU:1393-01

Debbie I think we're looking at these, but to tell you the truth I can't remmbre

Retro Convertors	 	
Eastern		
Central		
Western		
Eastern		

Debbie.....these are the files...

the no no chan

<u>}</u>	MCP#:		
Original HCCSJ results:	Specimen #	98: SU9388	
	ER/PR	N/N	
	Diagnosis	High grade DCIS	
Mount Sinai results	Diagnosis	DCIS	
Current Status	Specimen #	98: SU9388 notes 8mm invasive with background of DCIS	
	MCP#:		
Original HCCSJ results	Specimen #	97: SU007090	
	ER/PR	N/N	 ``
	Diagnosis	1.5 mm invasive	- CV
Mount Sinai results:	Diagnosis	DCIS	
Current Status		97: SU007090 1.2 mm invasive	

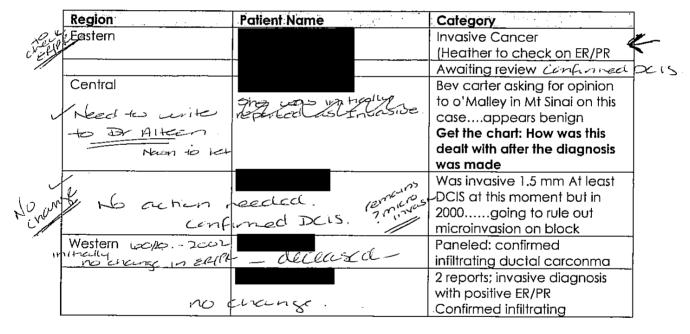

## Other

Specimen number SU:1393-01

MCP#

ERIPE negatio. naw 50/50.

Debbie I think we're looking at these, but to tell you the truth I can't remmbre J

Retro Convertors	and and
Eastern	1 51
Central	
Western	
Eastern	alreading fold

ì

	MCP#:	
Original HCCSJ results:	Specimen #	98: SU9388
	ER/PR	N/N
	Diagnosis	High grade DCIS
Mount Sinai results	Diagnosis	DCIS
Current Status	Specimen #	98: SU9388 notes 8mm invasive with
		background of DCIS
	MCP#:	
Original HCCSJ results	Specimen #	97: SU007090
· · · ·	ER/PR	N/N
	Diagnosis	1.5 mm invasive
Mount Sinai results:	Diagnosis	DCIS
Current Status		97: SU007090 1.2 mm invasive

Debbie.....these are the files...

Region	Patient Name	Category
Eastern		Invasive Cancer
		(Heather to check on ER/PR
		Awaiting review
Central		Bev carter asking for opinion
		to o'Malley in Mt Sinai on this
	ļ	caseappears benign
		Get the chart: How was this
		dealt with after the diagnosis
<u></u>		was made
		Was invasive 1.5 mm At least
		DCIS at this moment but in
		2000going to rule out
		microinvasion on block
Western		Paneled: confirmed
		infiltrating ductal carconma
		2 reports; invasive diagnosis
		with positive ER/PR
		Confirmed infiltrating

## <u>Other</u>

MCP# Specimen number SU:1393-01

Debbie I think we're looking at these, but to tell you the truth I can't remmbre

Retro Convertors		
Eastern		
Central		 
Western		 -
Eastern		 

	MCP#:	
Original HCCSJ results:	Specimen #	98: SU9388
	ER/PR	N/N
	Diagnosis	High grade DCIS
Mount Sinai results	Diagnosis	DCIS
Current Status	Specimen #	98: SU9388 notes 8mm invasive with
		background of DCIS
	MCP#:	
Original HCCSJ results	Specimen #	97: SU007090
	ER/PR	N/N
	Diagnosis	1.5 mm invasive
Mount Sinai results:	Diagnosis	DCIS
Current Status		97: SU007090 1.2 mm invasive

Debbie.....these are the files...

Region	Patient Name	Category
Eastern		Invasive Cancer
		(Heather to check on ER/PR
		Awaiting review
Central		Bev carter asking for opinion
		to o'Malley in Mt Sinai on this
		caseappears benign
		Get the chart: How was this
		dealt with after the diagnosis
		was made
		Was invasive 1.5 mm At least
		DCIS at this moment but in
		2000going to rule out
		microinvasion on block
Western		Paneled: confirmed
		infiltrating ductal carconma
		2 reports; invasive diagnosis
		with positive ER/PR
		Confirmed infiltrating

## <u>Other</u>

MCP# Specimen number SU:1393-01

Debbie I think we're looking at these, but to tell you the truth I can't remmbre

Retro Convertors		
Eastern		
Central		
Western		
Eastern		